Arcus aortae



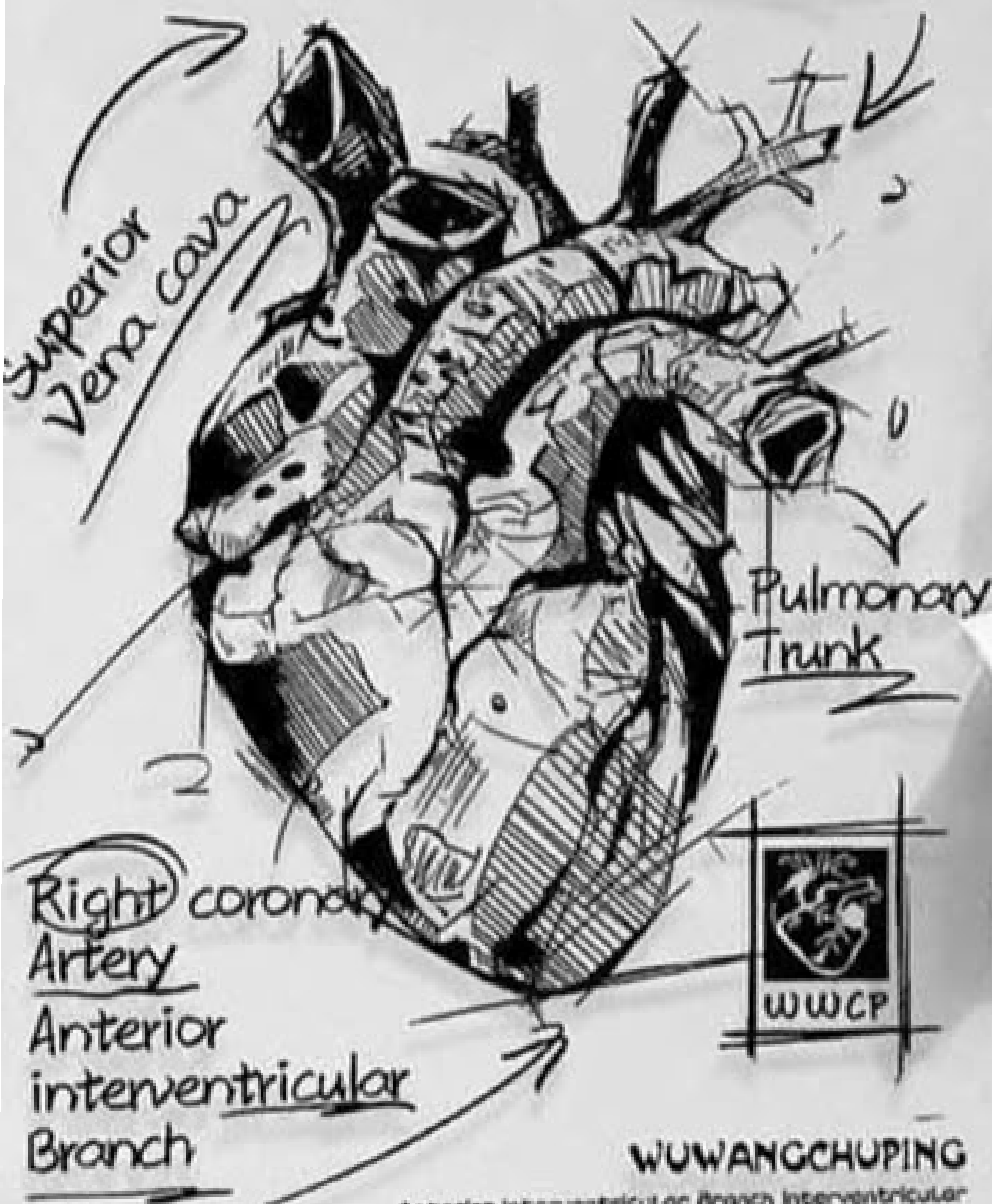

WUWANGCHUPING

Anterior Interventricular Branch Interventricular
Heart anatomy HEART ANATOMY