Arcus aortae



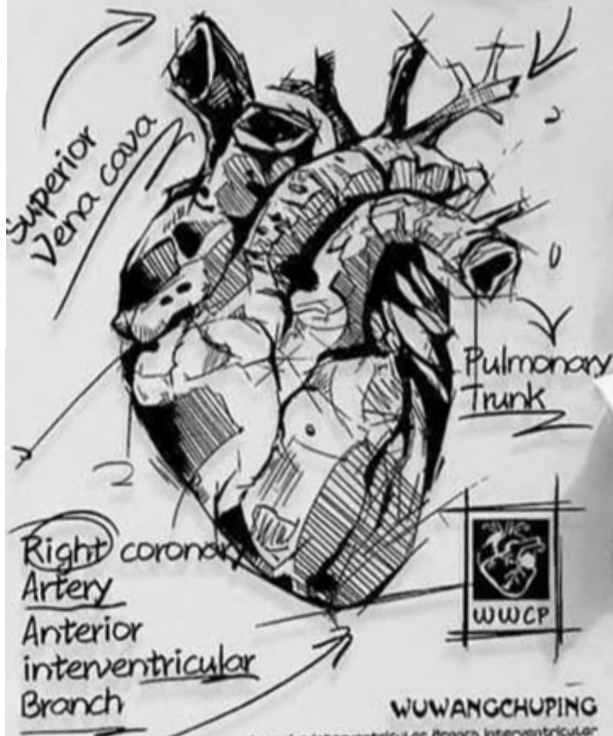

Superior  
Vena cava

Pulmonary  
Trunk

Right coronary  
Artery  
Anterior  
interventricular  
Branch



WUWANGCHUPING

Anterior Interventricular Branch Interventricular  
Heart anatomy HEART ANATOMY